Table of Contents

1. Forehead		
12 Overview		
14 Facial aging process		
15 Biomechanics		
19 Anatomic layers		
28 Neurovascular Structures		
2. Temples		
34 Overview		
36 Facial aging process		
37 Biomechanics		
40 Anatomic layers		
49 Neurovascular Structures		
3. Glabella		
56 Overview		
58 Facial aging process		
59 Biomechanics		
66 Anatomic layers		
72 Neurovascular Structures		
4. Supraorbital		
78 Overview		
80 Facial aging process		
81 Biomechanics		
84 Anatomic layers		
93 Neurovascular Structures		
5. Infraorbital		
98 Overview		
100 Facial aging process		
	101 Biomechanics	
	104 Anatomic layers	
	105 Neurovascular Structures	
6. Nose		
	120 Overview	
	122 Facial aging process	
	123 Biomechanics	
	128 Anatomic layers	
	138 Neurovascular Structures	
7. Medial Middle Face		
	144 Overview	
	146 Facial aging process	
	147 Biomechanics	
	150 Anatomic layers	
	160 Neurovascular Structures	
8. Lateral Middle Face		
	166 Overview	
	168 Facial aging process	
	169 Biomechanics	
	172 Anatomic layers	
	180 Neurovascular Structures	
9. Lips		
	186 Overview	
	188 Facial aging process	
	189 Biomechanics	
	192 Anatomic layers	
	205 Neurovascular Structures	
10. Chin		
	214 Overview	
	216 Facial aging process	
	217 Biomechanics	
	220 Anatomic layers	
	229 Neurovascular Structures	
11. Jawline		
	234 Overview	
	236 Facial aging process	
	237 Biomechanics	
	240 Anatomic layers	
	249 Neurovascular Structures	
12. Neck		
	254 Overview	
	256 Facial aging process	
	257 Biomechanics	
	260 Anatomic layers	
	267 Neurovascular Structures	
13. Overview		
	274 Anatomic systems of the face	
Appendix		
	294 References	
	299 Index	

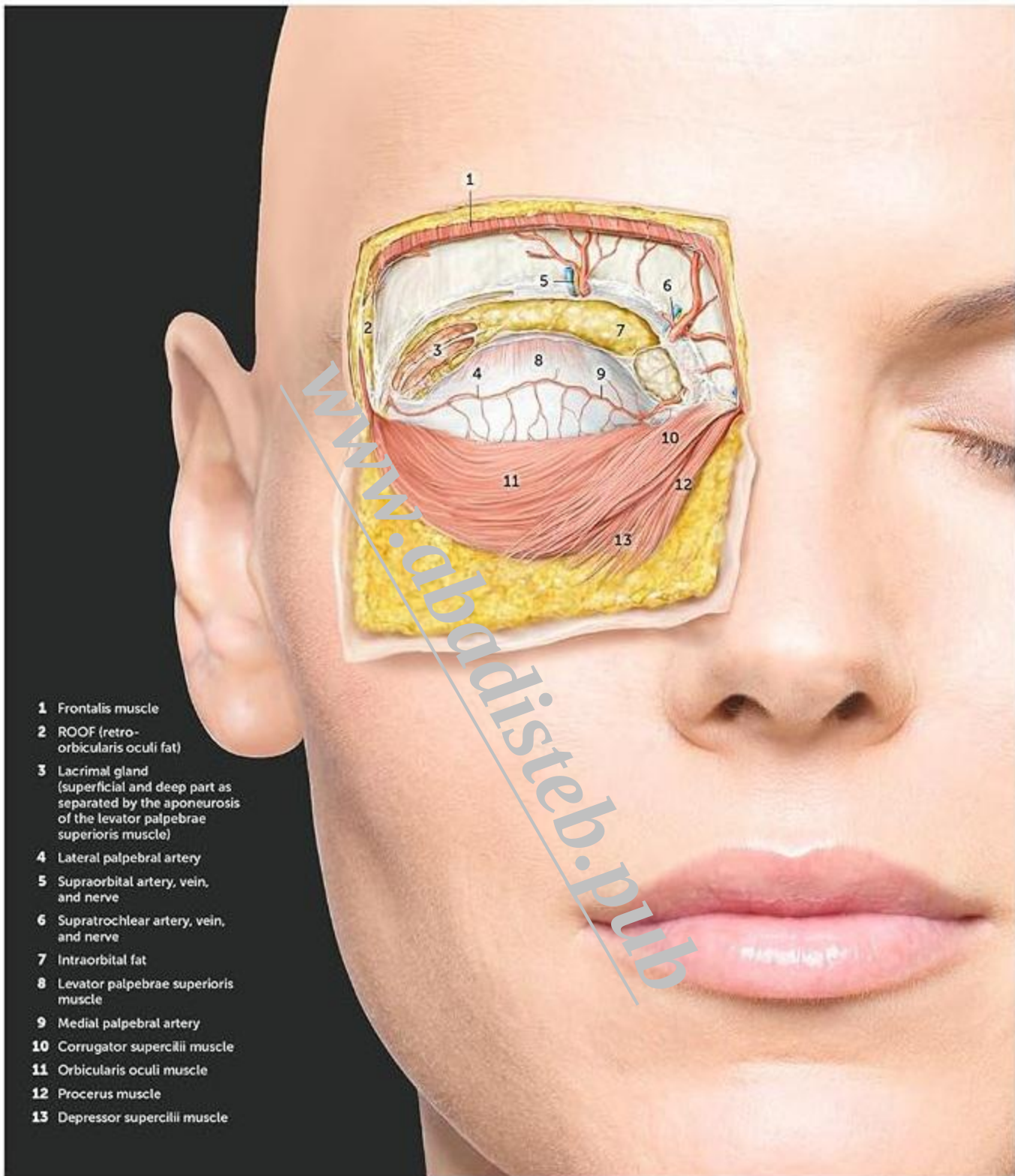

8 Reflection of the skin, the superficial fatty layer, the orbicularis oculi muscle, the depressor supercilii muscle, the procerus muscle, the corrugator supercilii muscle, and the orbital septum, exposing the lacrimal gland and the intraorbital fat pads.

- 1 Skin
- 2 Superficial fatty layer
- 3 Platysma muscle
- 4 Subplatysmal fatty layer
- 5 Cervical branch(es) of the facial nerve
- 6 External jugular vein
- 7 Anterior jugular vein
- 8 Deep cervical fascia
- 9 Projection of sternocleidomastoid muscle



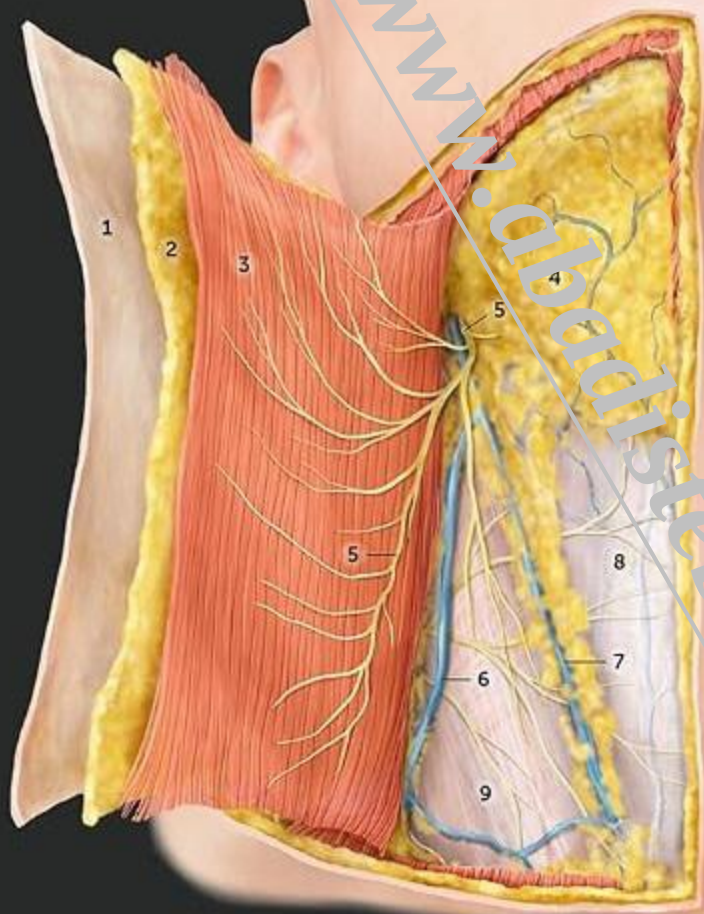

5 Reflection of the skin, the superficial fatty layer, and of the platysma muscle, exposing the subplatysmal fatty layer.



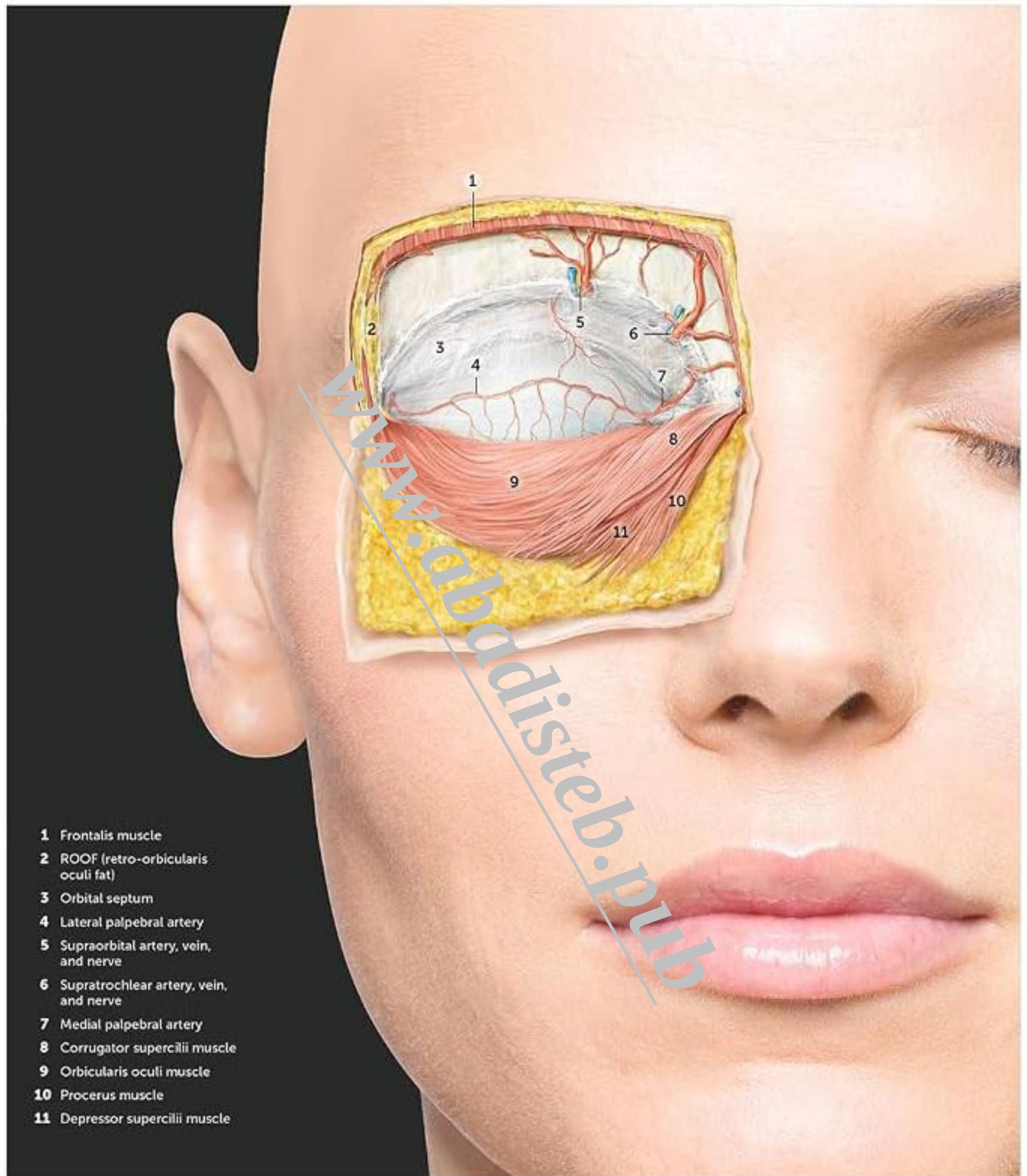

7 Reflection of the skin, the superficial fatty layer, the orbicularis oculi muscle, the depressor supercilii muscle, the procerus muscle, and the corrugator supercilii muscle exposing, the supraorbital and supratrochlear neurovascular bundles as they penetrate the orbital septum.



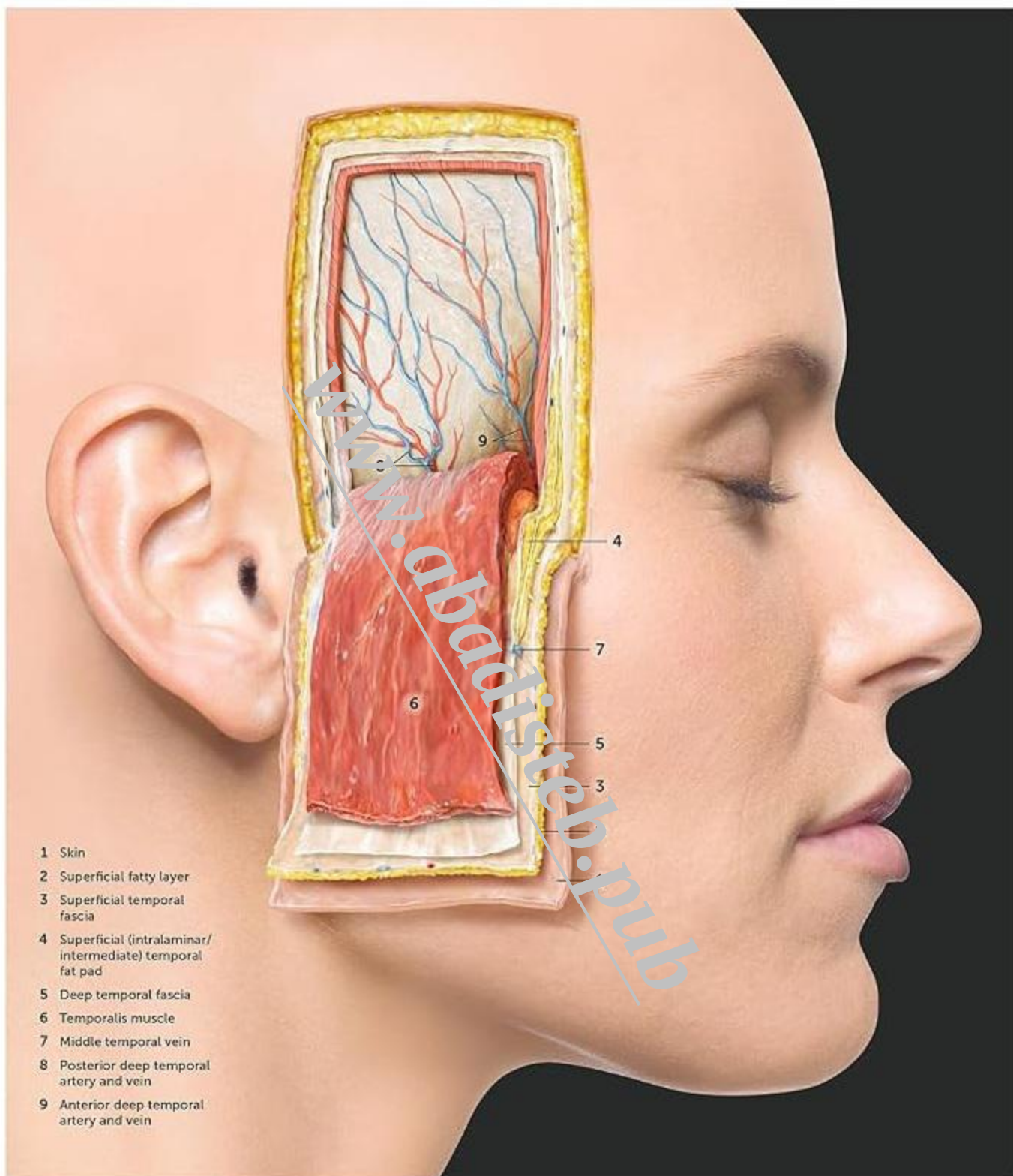

8 Reflection of the skin, superficial fatty layer, superficial temporal fascia, deep temporal fascia, and of the temporalis muscle; exposure of the anterior and posterior deep temporal arteries.



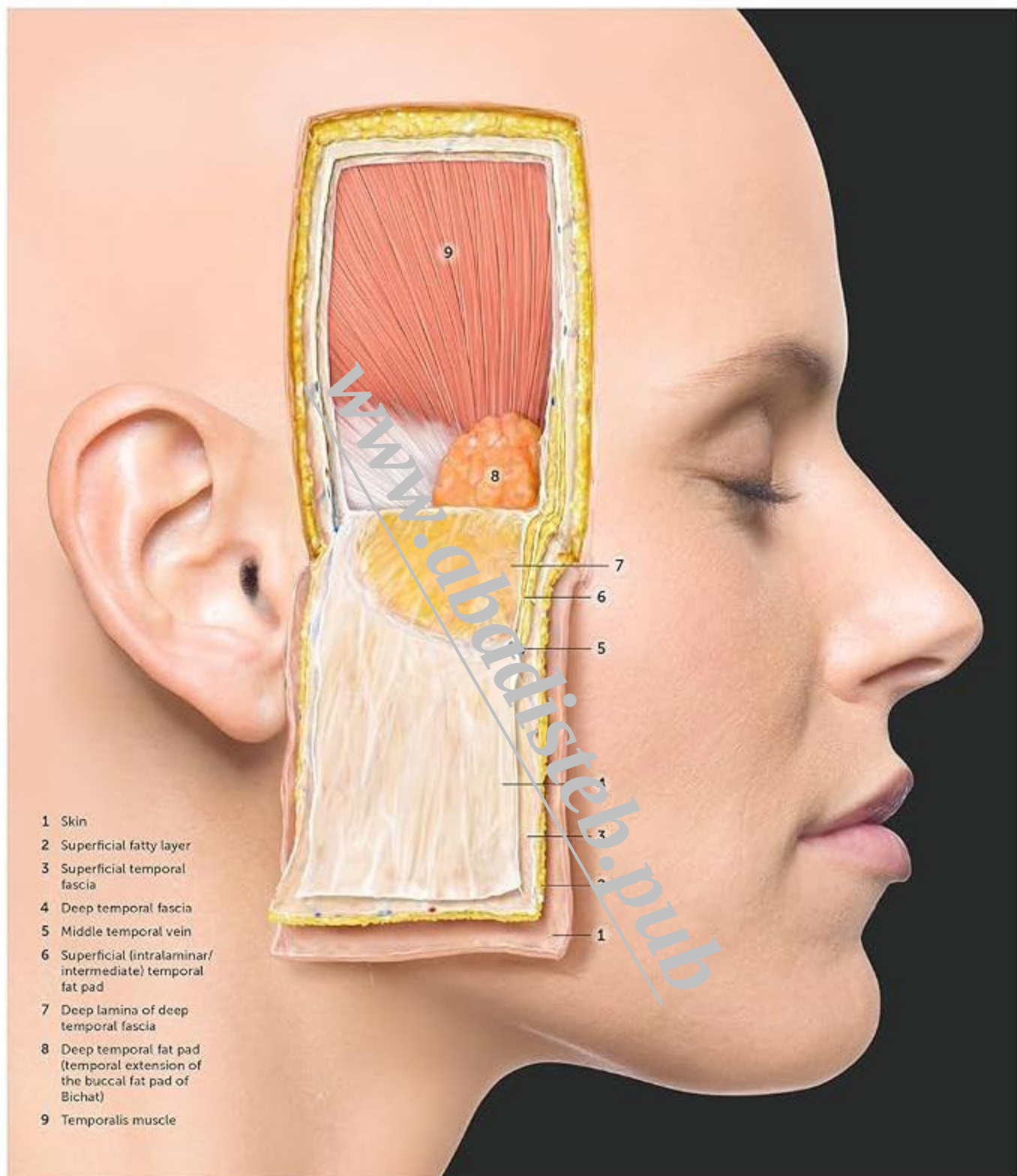

7 Reflection of the skin, superficial fatty layer, superficial temporal fascia, and deep temporal fascia; exposure of the temporalis muscle and of the deep temporal fat pad (the temporal extension of the buccal fat pad of Bichat).



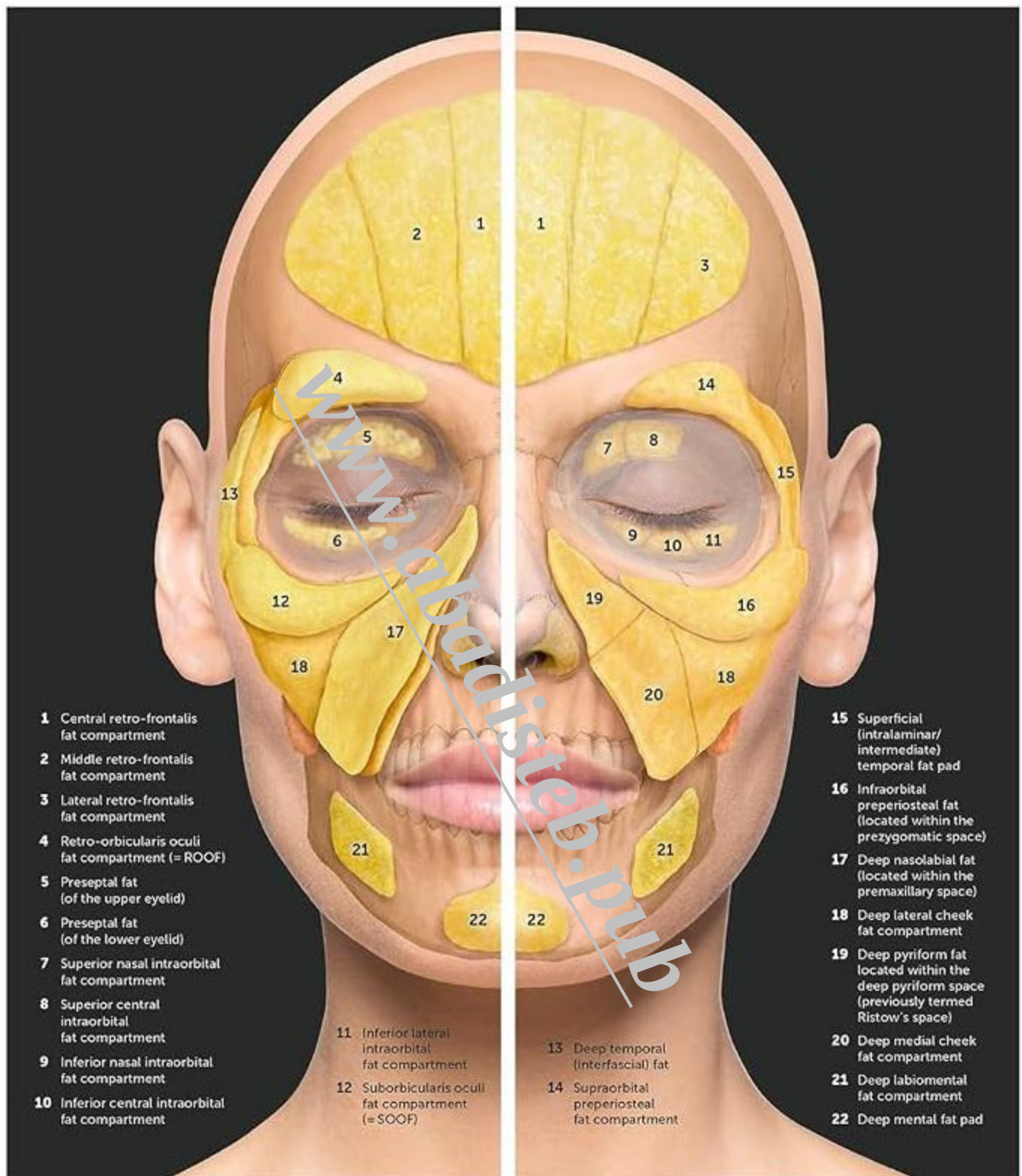

8 Deep fat compartments of the face (frontal view). The right facial side shows the intermediate fat compartments (SOOF and premaxillary space), whereas the left facial side shows the true deep fat compartments (deep medial and lateral cheek fat compartments).



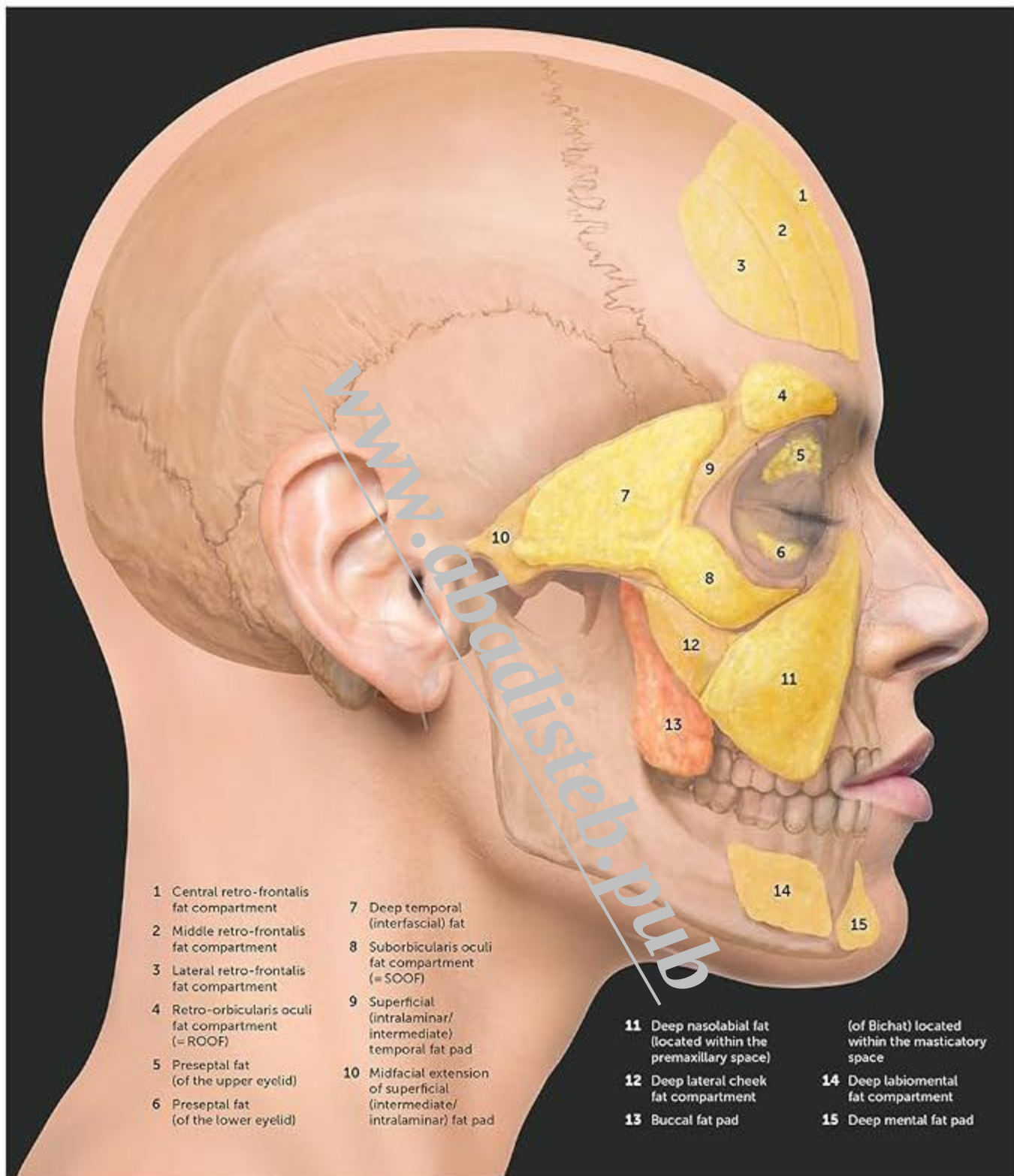

7 Deep fat compartments of the face (lateral view).

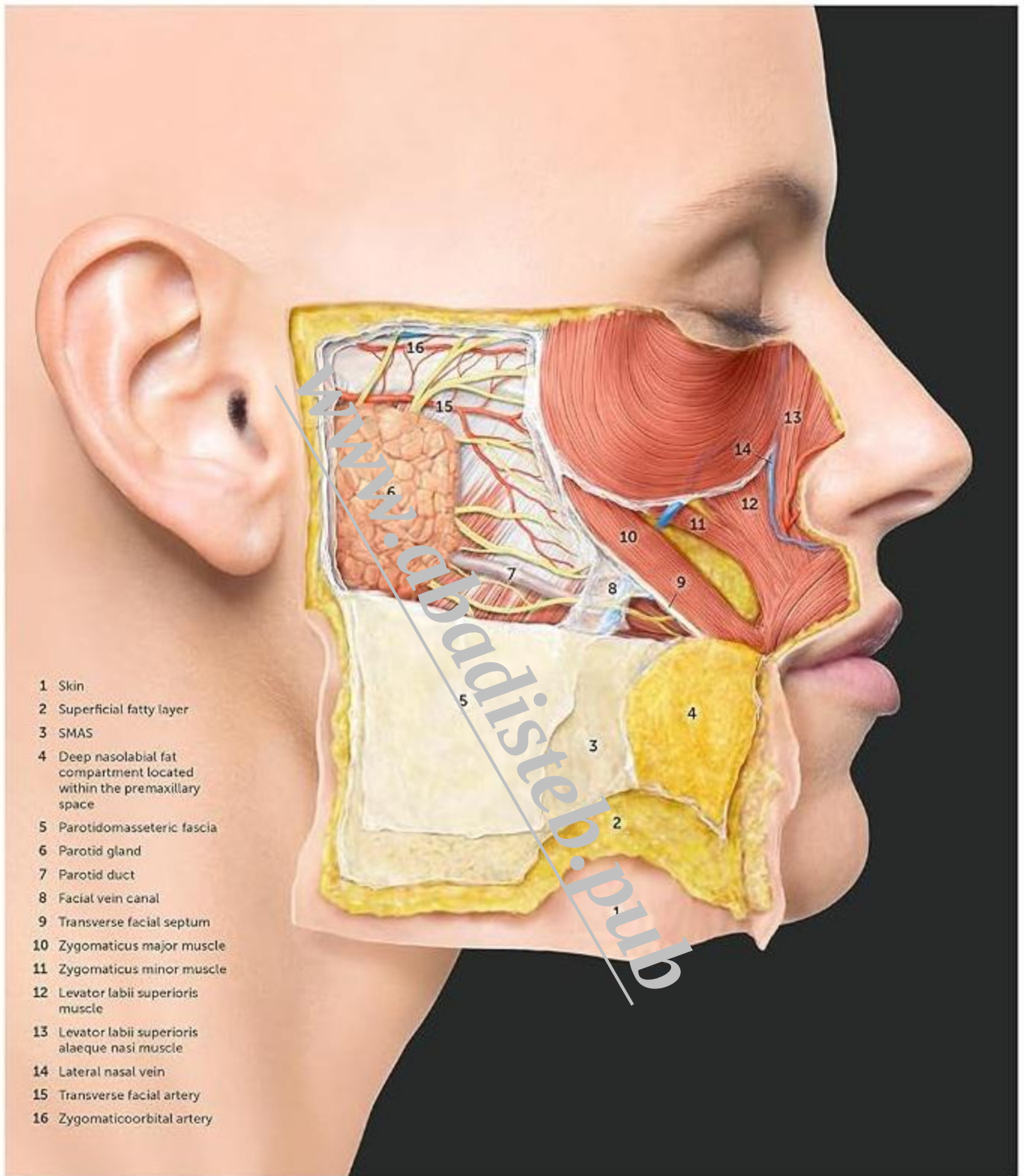

6 Reflection of the skin, the superficial fatty layer, the SMAS, and the parotidomasseteric fascia exposing the parotid gland.



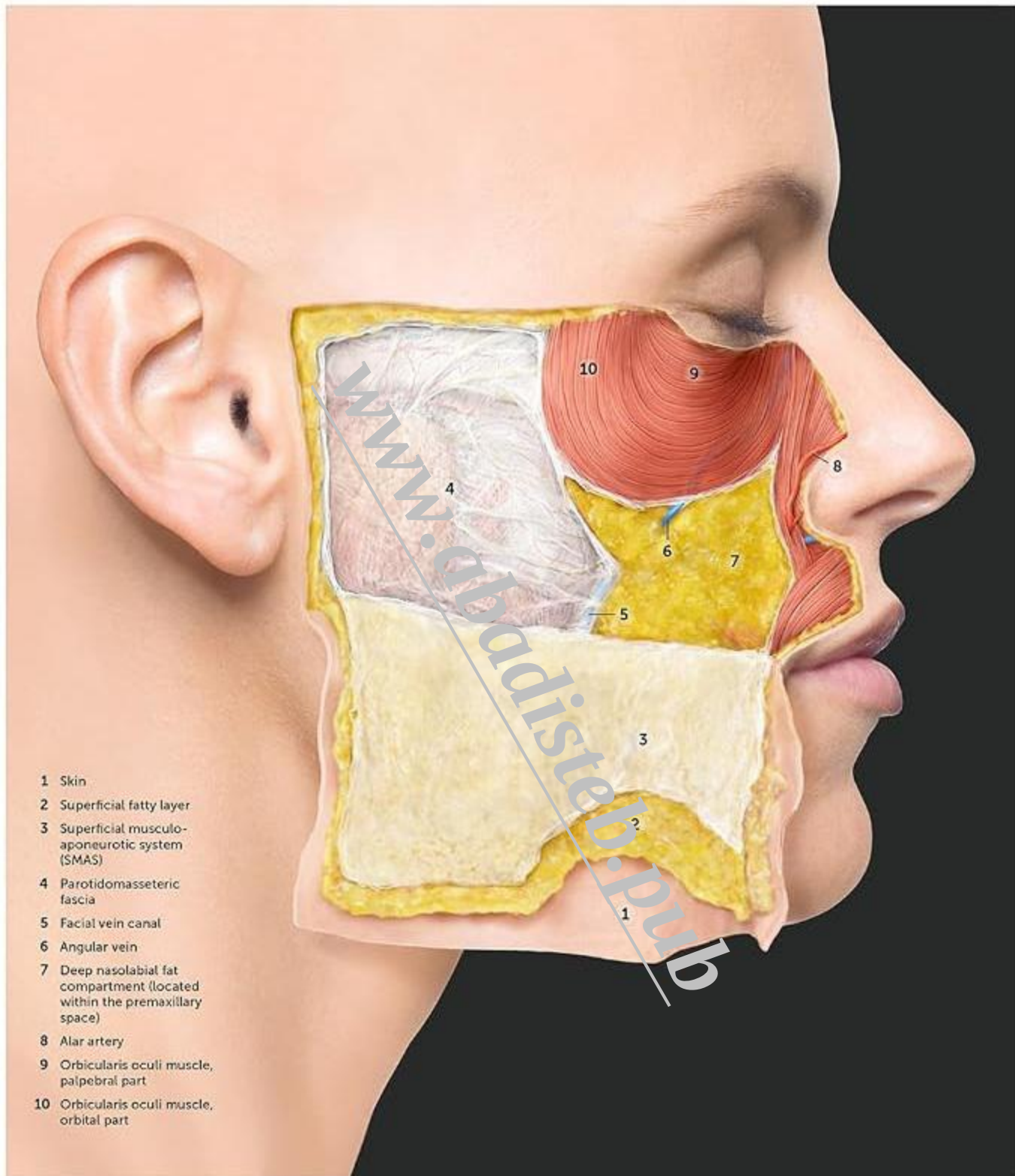

5 Reflection of the skin, the superficial fatty layer, and of the SMAS, exposing the parotidomasseteric fascia.

- 1 Skin
- 2 Superficial fatty layer
- 3 Platysma muscle
- 4 Deep cervical fascia
- 5 Cervical branch(es) of the facial nerve
- 6 External jugular vein
- 7 Anterior jugular vein
- 8 Projection of the submandibular gland
- 9 Projection of the sternocleidomastoid muscle



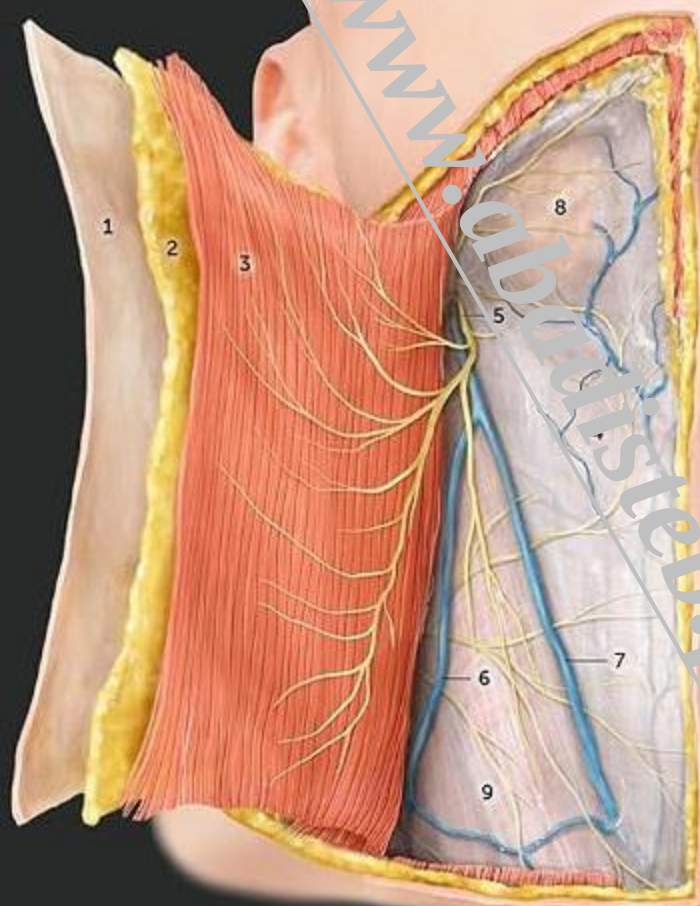

6 Reflection of the skin, the superficial fatty layer, the platysma muscle, and removal of the subplatysmal fatty layer, exposing the deep cervical fascia.